## Plexus brachialis



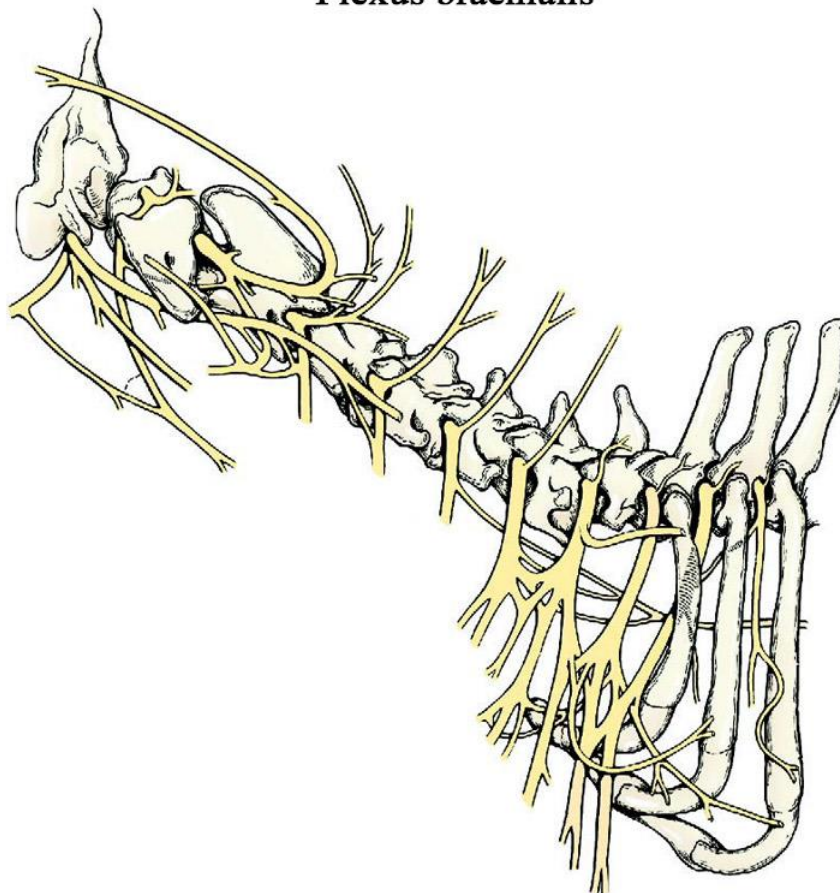

### Main nerves on forelimb

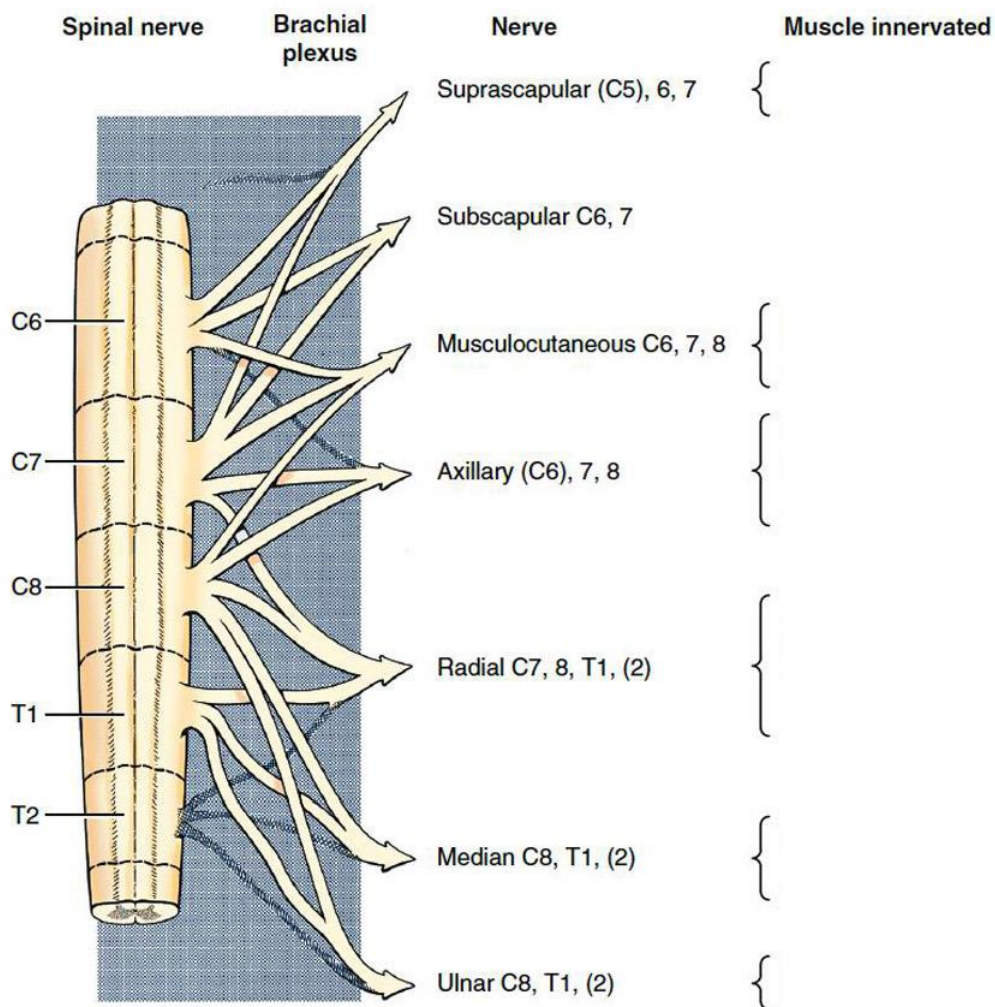

## Plexus brachialis (eq)

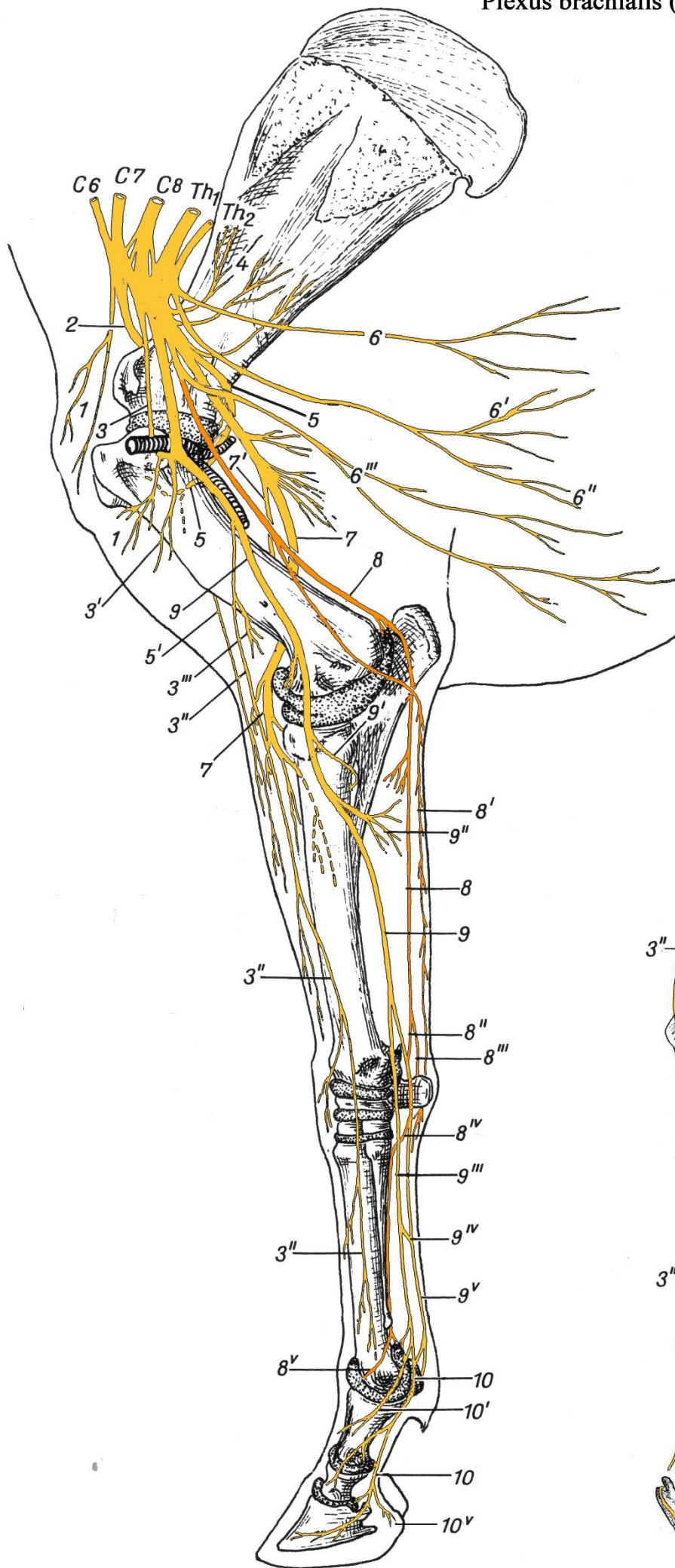

- 1) Nn. pectorales craniales
- 2) N. suprascapularis
- 3) N. musculocutaneus
  - 3<sup>i</sup>) r. muscularis proximalis
  - 3<sup>ii</sup>) N. cutaneus antebrachii medialis
  - 3<sup>iii</sup>) r. muscularis distalis
- 4) Nn. subscapulares
- 5) N. axillaris
  - 5<sup>i</sup>) N. cutaneus antebrachii cranialis
- 6) N. thoracicus longus
  - 6<sup>i</sup>) N. thoracodorsalis
  - 6<sup>ii</sup>) N. thoracicus lateralis
  - 6<sup>iii</sup>) Nn. pectorales caudales
- 7) N. radialis
  - 7<sup>i</sup>) N. cutaneus antebrachii lateralis
- 8) N. ulnaris
  - 8<sup>i</sup>) N. cutaneus antebrachii caudalis
  - 8<sup>ii</sup>) r. palmaris
  - 8<sup>iii</sup>) r. dorsalis
  - 8<sup>iv</sup>) r. profundus
  - 8<sup>v</sup>) N. metacarpeus palmaris medialis
  - 8<sup>vi</sup>) N. metacarpeus palmaris lateralis
- 9) N. medianus
  - 9<sup>i</sup>) N. interosseus antebrachii
  - 9<sup>ii</sup>) rr. musculares
  - 9<sup>iii</sup>) N. palmaris medialis
  - 9<sup>iv</sup>) r. communicans
  - 9<sup>v</sup>) N. palmaris lateralis
- 10) N. digitalis palmaris medialis
  - 10<sup>i</sup>) r. dorsalis phalangis proximalis
  - 10<sup>v</sup>) r. tori digitalis
- 11) N. digitalis palmaris lateralis
  - 11<sup>i</sup>) r. dorsalis phalangis proximalis
  - 11<sup>ii</sup>) r. dorsalis phalangis mediae
  - 11<sup>iii</sup>) r. coronalis
  - 11<sup>iv</sup>) r. dorsalis phalangis distalis

medialis



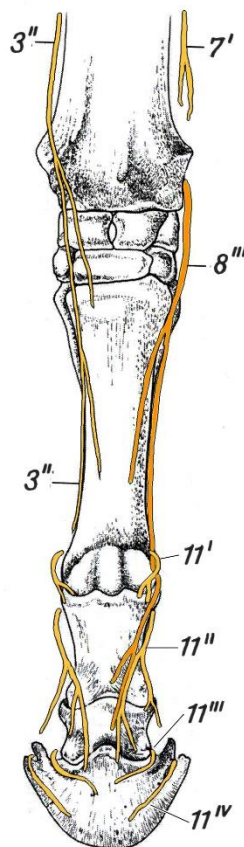

dorsalis



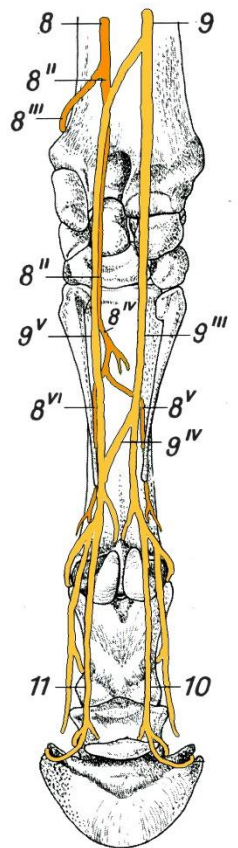

palmaris



Plexus brachialis (ca)



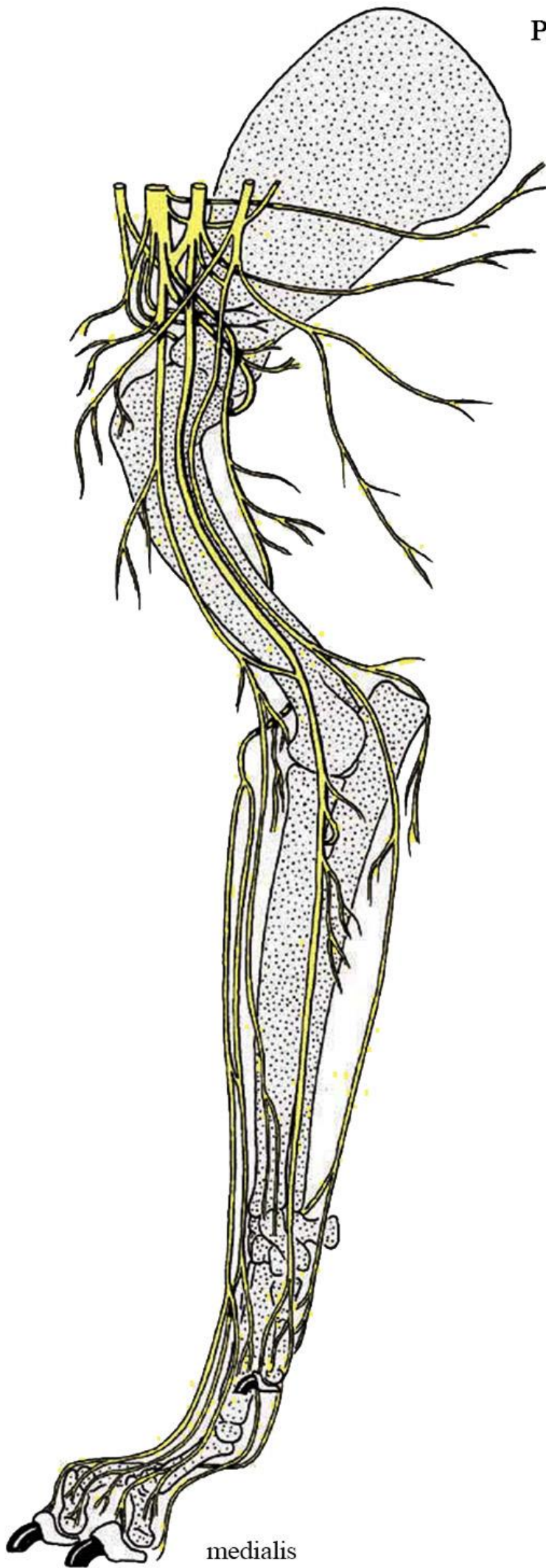

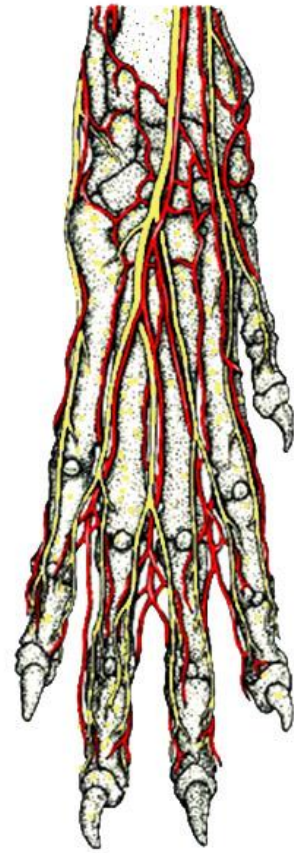

dorsalis



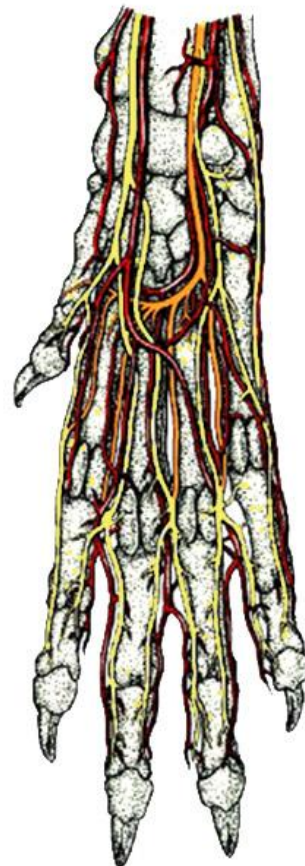

palmaris

Nerve supply on the distal forelimb (ca)

